



Case presentation 2:



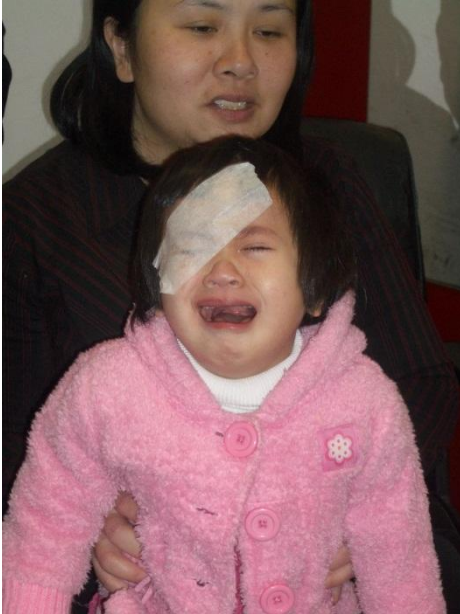

LW

DOB 16/3/2009

WL

- BH: 37w GA
- Investigation for SGA (1825g): CMV PCR +ve (Urine), No calcification on MRI, No hearing loss.
- Developmental Delay
- Slow to feed
- Metabolic & genetic investigation : Nil
- FHx: Nil

- 2 y o was first Seen in Dr Kowal's clinic
- c/o Torticollis since 8 m o
- Physiotherapy

L.W

- RT
- LIO⁺
- When EE fixate – no Head Tilt

- Diagnoses:
- Ocular Torticollis
- Antenatal CMV infection



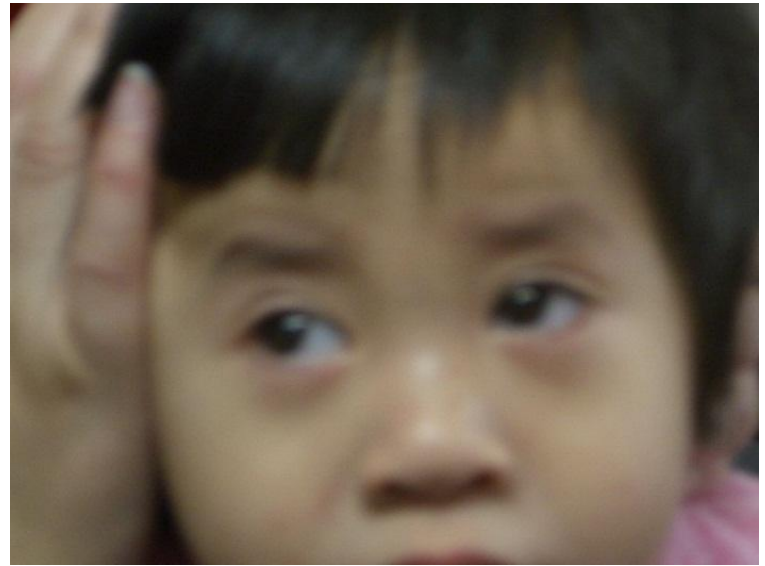

LIO OA



R head
tilt



On Monocular occlusion – No AHP

