

What happens in a squint operation

Private Eye Clinic

Pix are from Dr Ken Wright

Starting ...

B

Figure 10-4A. The small Steven's hook is under the medial rectus muscle, pulling the

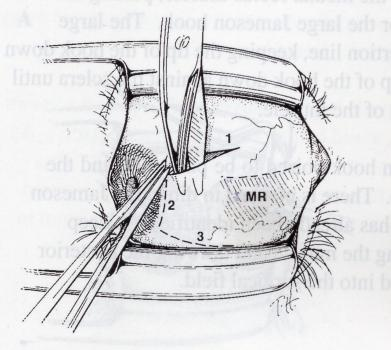

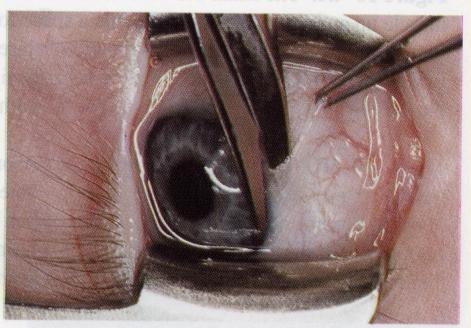

FIGURE 10-1

Suturing the muscle....

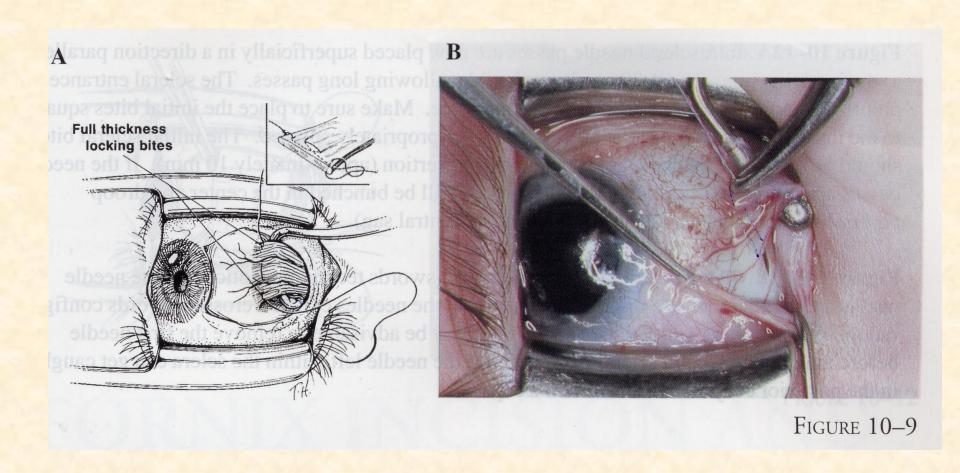

Cutting the muscle from the globe..

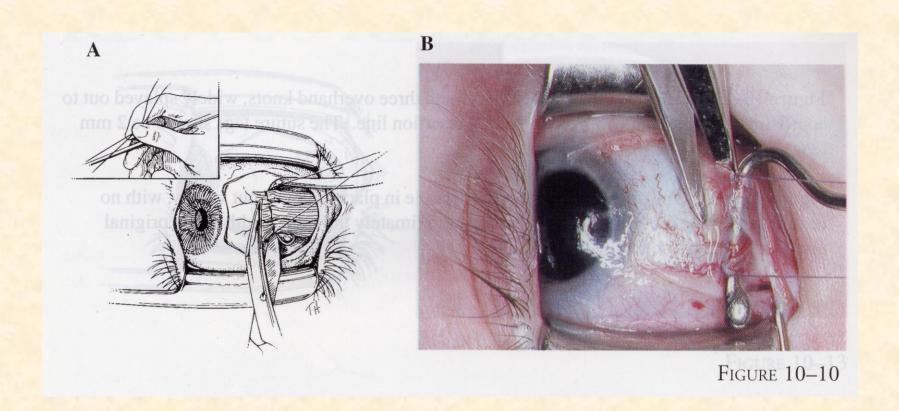

Stitching the muscle into its new position

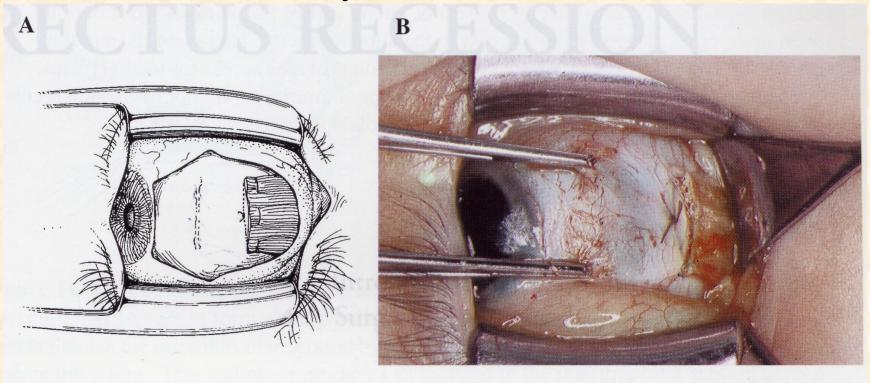

FIGURE 10–13

Putting the 'skin' on the front of the eye back into place

